# The autonomic nervous system



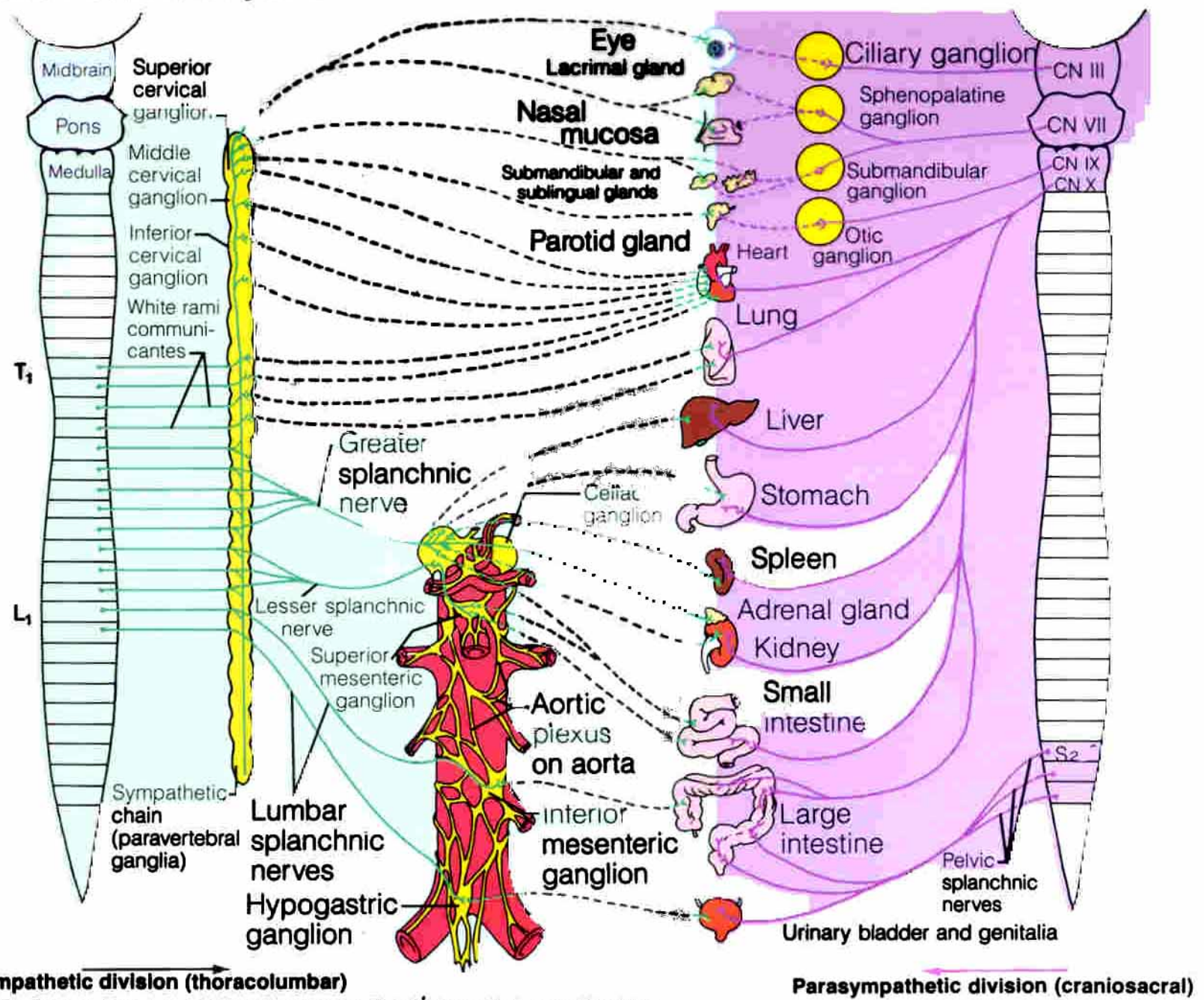

**Sympathetic division (thoracolumbar)**

**Parasympathetic division (craniosacral)**